

Spot diagnosis

By DR/Aliaa omar El hady

17-8-2016

Spot diagnosis (1)



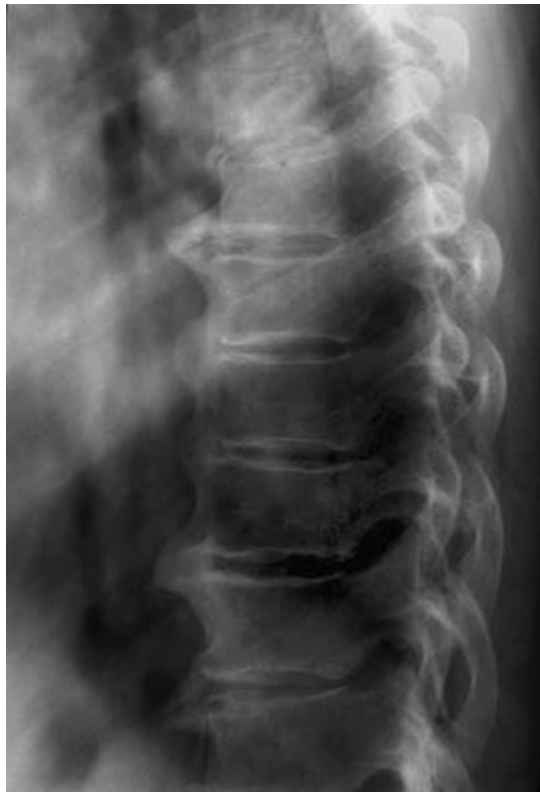

Abuelgasim Elamin Eisa DISH



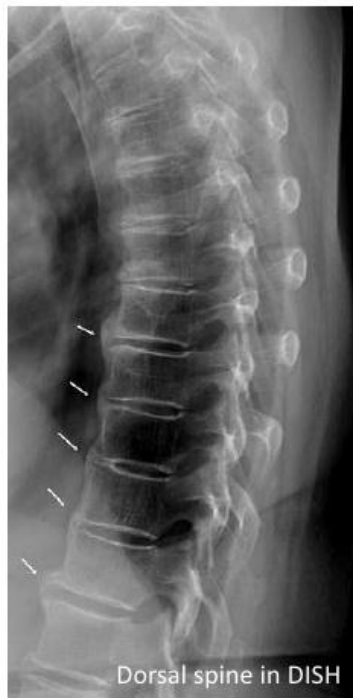

Dorsal spine in DISH



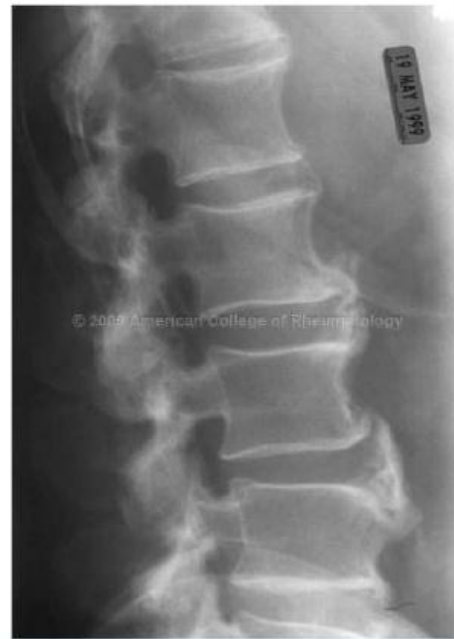

Lumbar spine with early changes of DISH

Flowing wax app of bridging enthesophytes

Aliaa Omar El-hady

Final answer:

DISH syndrome in dorsal spine

... the winner is [Samarino Helal](#)...thanks to you all



Spot diagnosis (2)



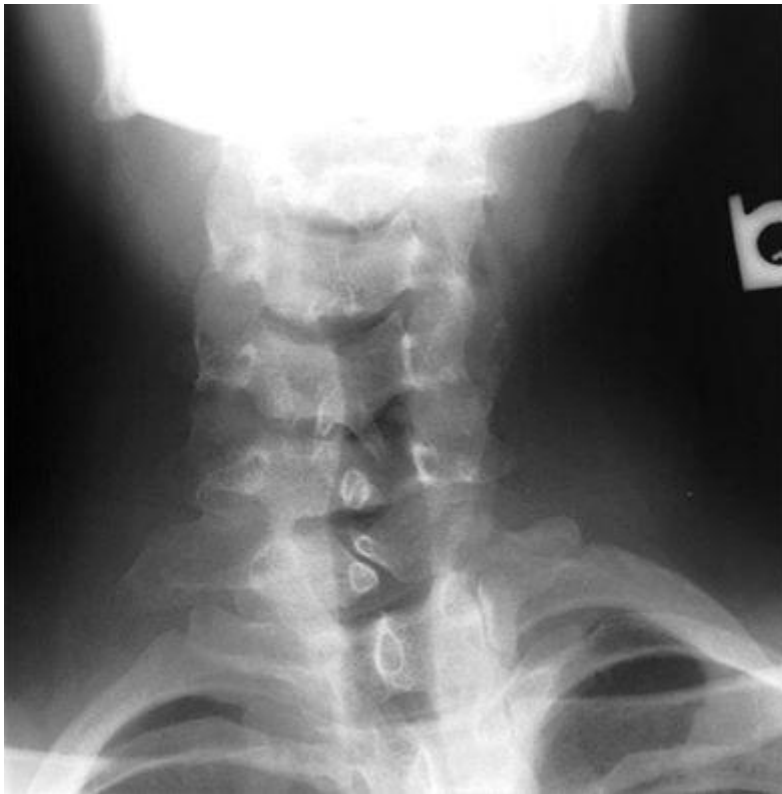

[Aliaa Omar El-hady](#)

Final answer:

Spina bifida with incomplete Rt. cervical rib

...the winner is [Neveen Arafa](#)...thanks to you all



Spot diagnosis (3)



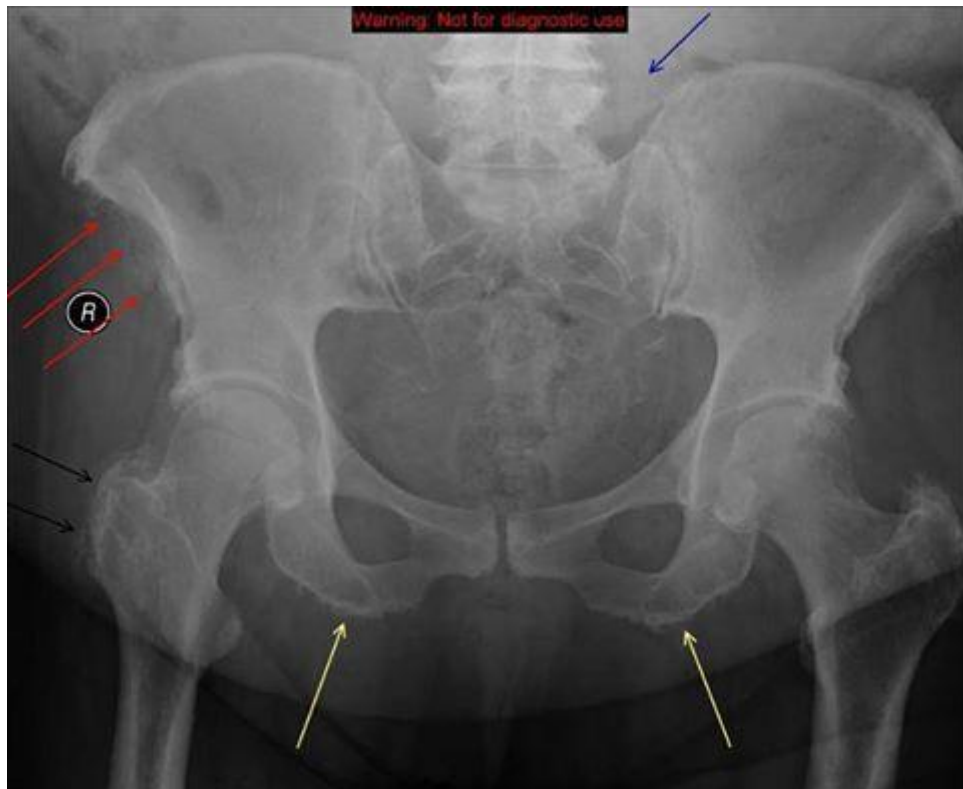

[Aliaa Omar El-hady](#)

Final answer:

Fluffy appearance...Enthesitis with Syndesmophytes in sero-ve SPA

... the winner is [Amg Amg](#)



Spot diagnosis (4)

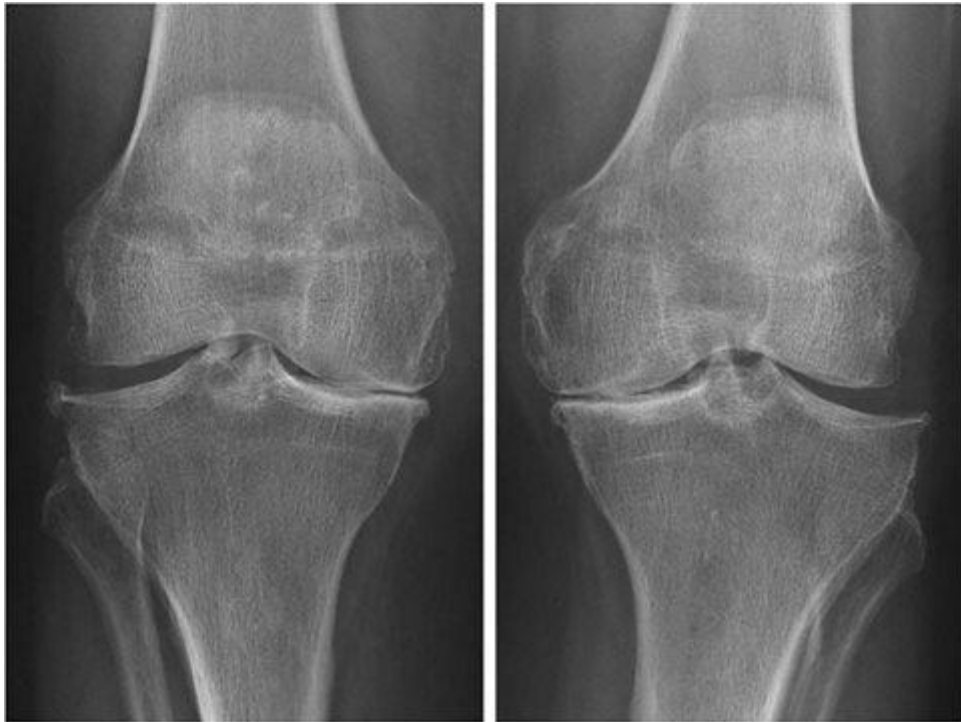

Samarino Helal Sever bilateral OA grade 4????

Aliaa Omar El-hady grade 3

Aliaa Omar El-hady

Kellgren & Lawrence Grading System: Knee OA



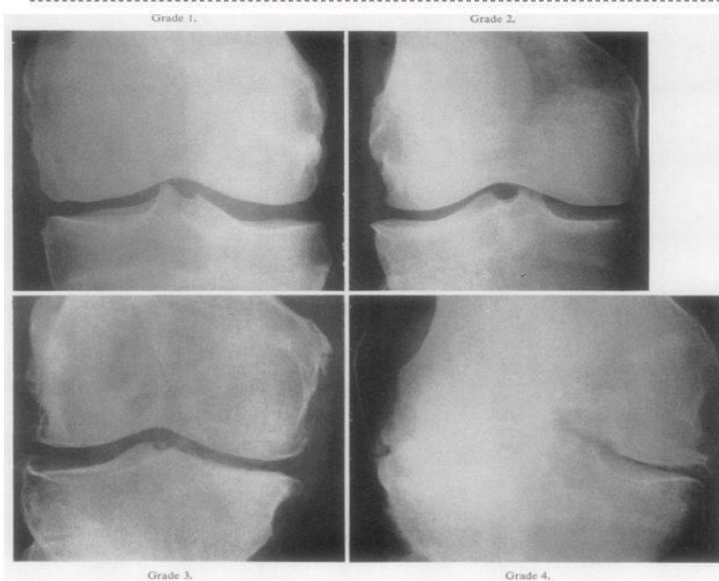

- 0 No osteophytes, no OA
- 1 Doubtful osteophytes
- 2 Minimal osteophytes, possibly with narrowing, cysts and sclerosis
- 3 Moderate or definite osteophytes with moderate joint space narrowing
- 4 Severe with large osteophytes and definite joint space narrowing

[Aliaa Omar El-hady](#)

حاساك مش مقتنعة انها 3



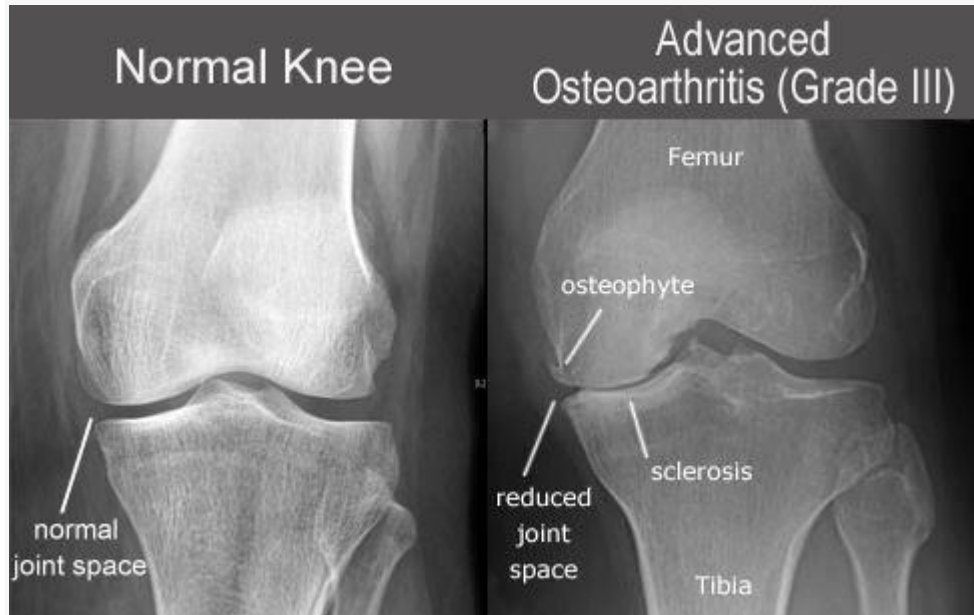

[Aliaa Omar El-hady](#)

Final answer:

Severe OA both knees (Narrowing joint space of medial compartment of both knees ; osteophytes ;subcondral sclerosis)

... first answer is [Dalia Hussien Kamel](#) but the best answer is [Tamer Elfarahaty](#)...thanks to you all



Spot diagnosis (5)



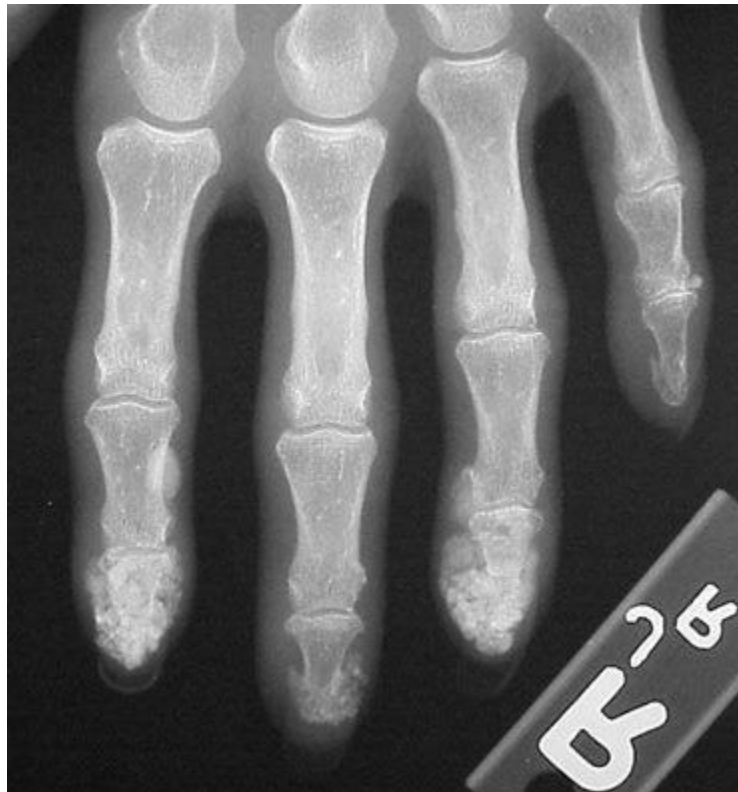

[Aliaa Omar El-hady](#)

Final answer:

Extensive Calcinosis with acro-osteolysis in Scleroderma (CREST)

... the winner is [Hemat Moustafa](#)...thanks to you all



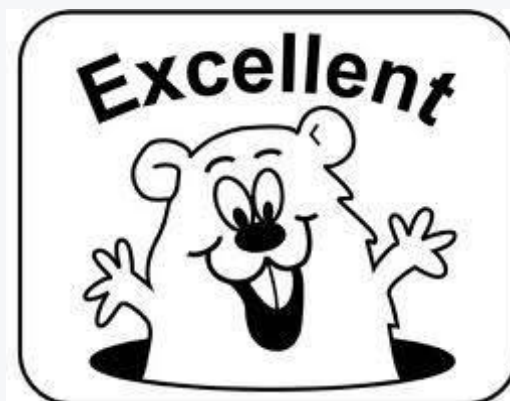

Spot diagnosis (6)



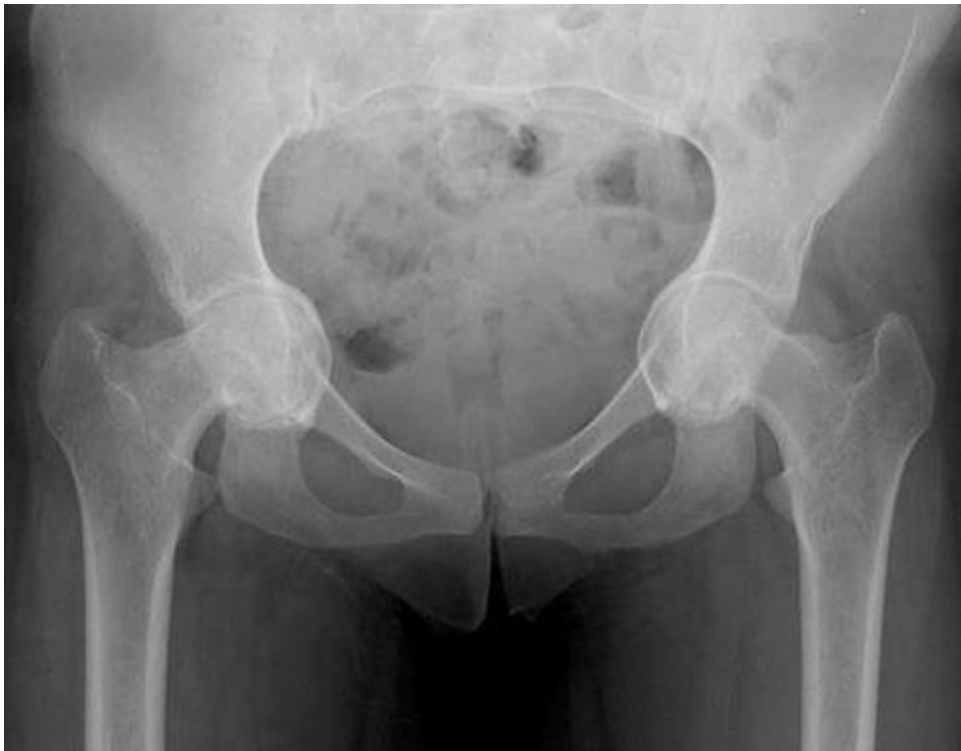

[Aliaa Omar El-hady](#)

Final answer:

Bil ptotusio acetabuli with OA of both hips

.... first winner answer is [Amg Amg](#), and the best answer is [Tamer Elfarahaty](#)... thanks to you all



Spot diagnosis (7)



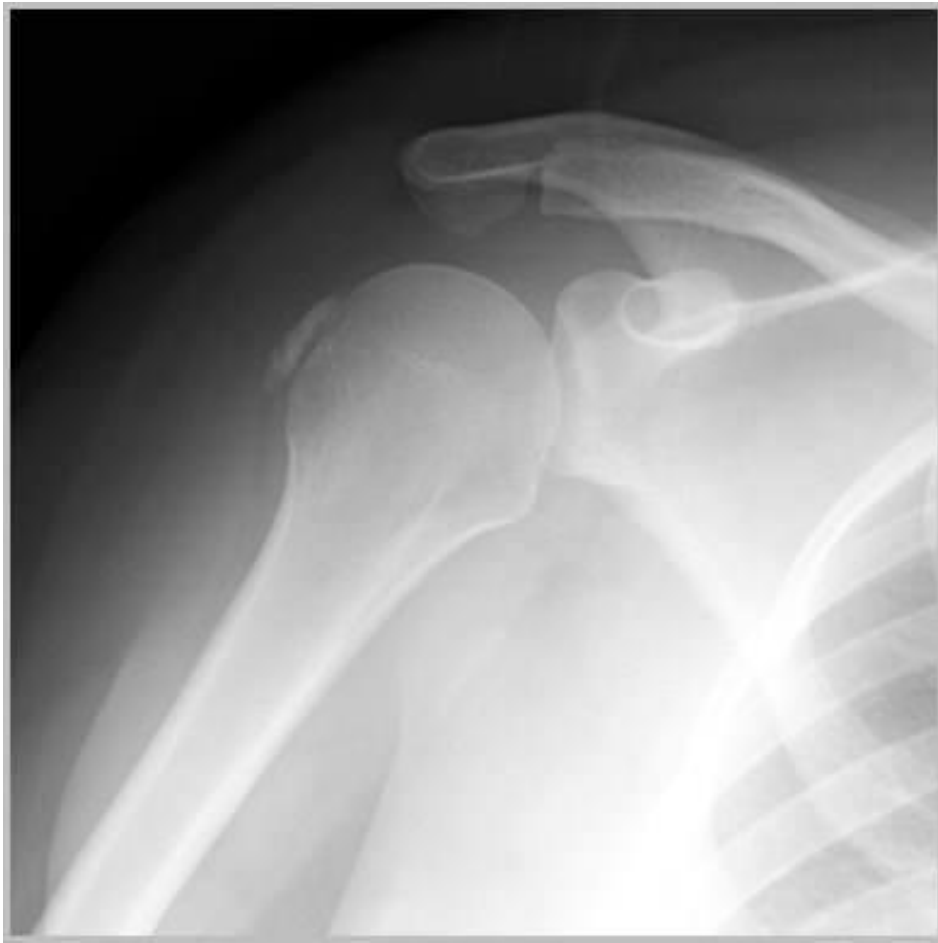

[Aliaa Omar El-hady](#)

Final answer:

Calcific bicipital tendinopathy

...the winner is [Tamer Elfarahaty](#)



[Aliaa Omar El-hady](#) This is the Calcified supraspinatus tendenitis للتفرقة



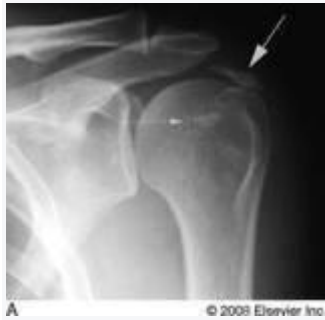

[Ehab Ahmed](#)

معلش يا دكتورة... انا مش ملاحظ الفرق..
افرق ازاي؟؟

[Aliaa Omar El-hady](#) [Ehab Ahmed](#) [See](#) شوف الكومنتات اللى تحتها
[Translation](#)

[Aliaa Omar El-hady](#) Calcified supraspinatus tendenitis



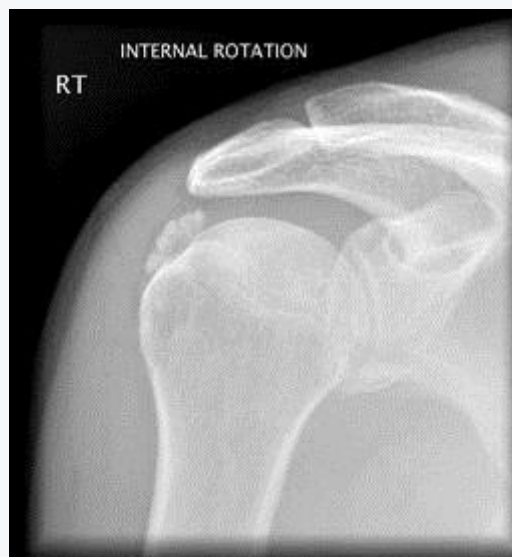

[Aliaa Omar El-hady](#) Calcified supraspinatus tendenitis



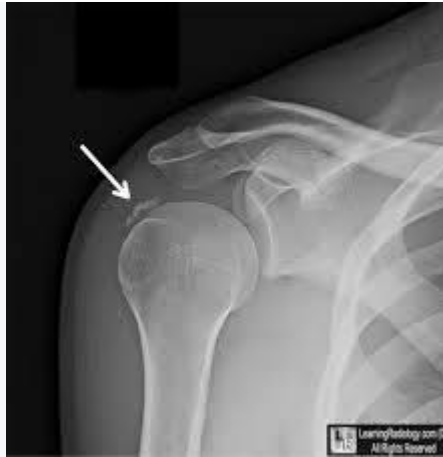

Aliaa Omar El-hady Calcified supraspinatus tendinitis



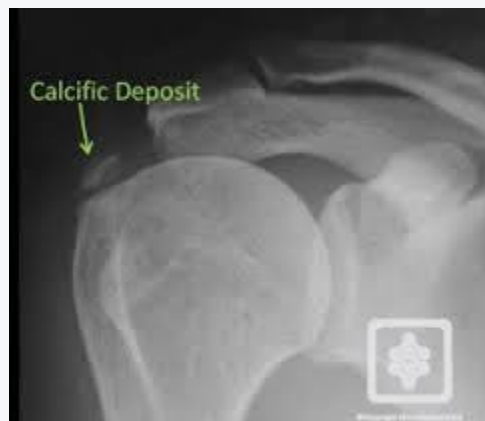

Aliaa Omar El-hady Ehab Ahmed



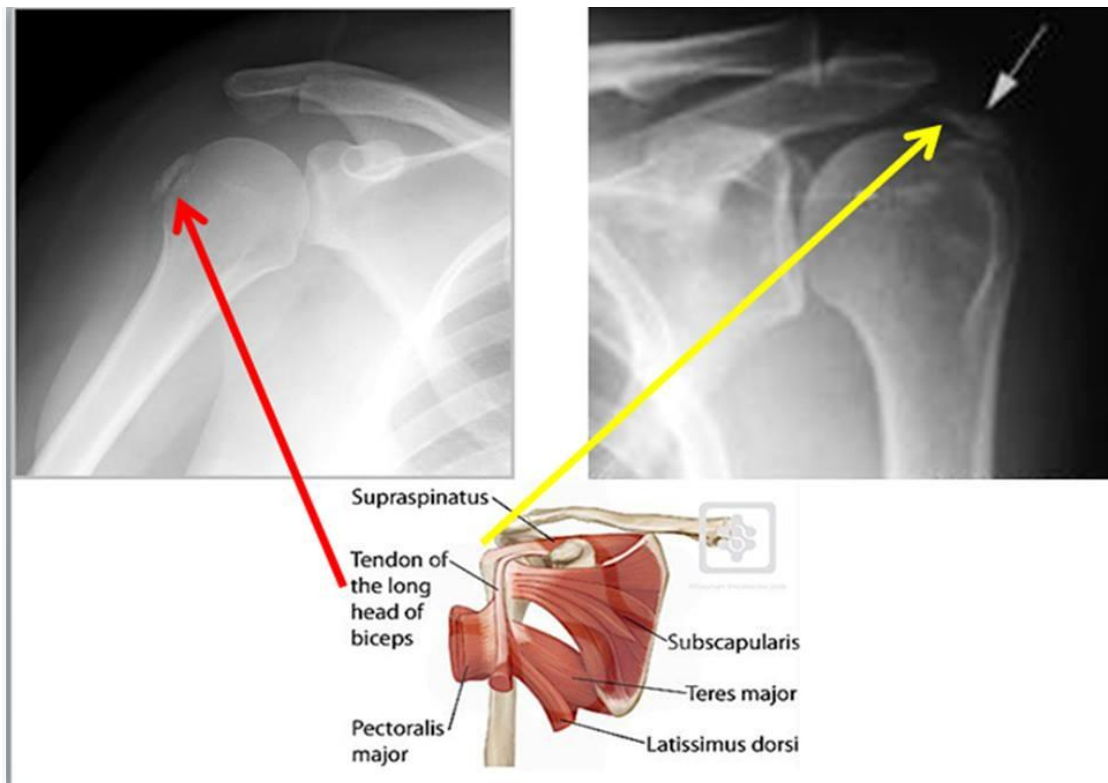

Ehab Ahmed Thank you

Spot diagnosis (8)



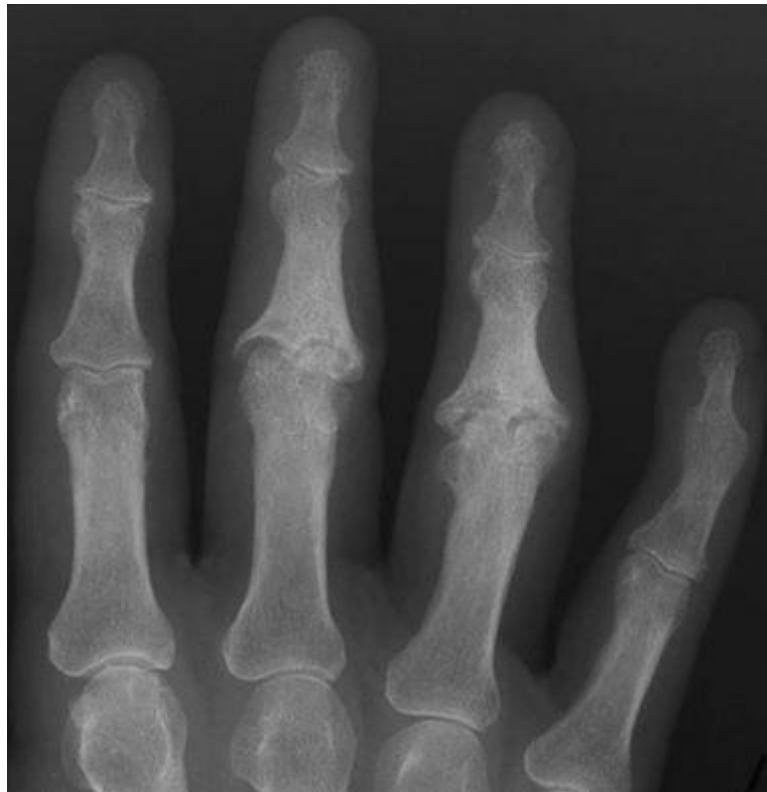

Aliaa Omar El-hady

Final answer:

Sea Gull wing appearance in erosive OA

.... the winner is [Amg Amg](#)...thanks to you all



Spot diagnosis (9)



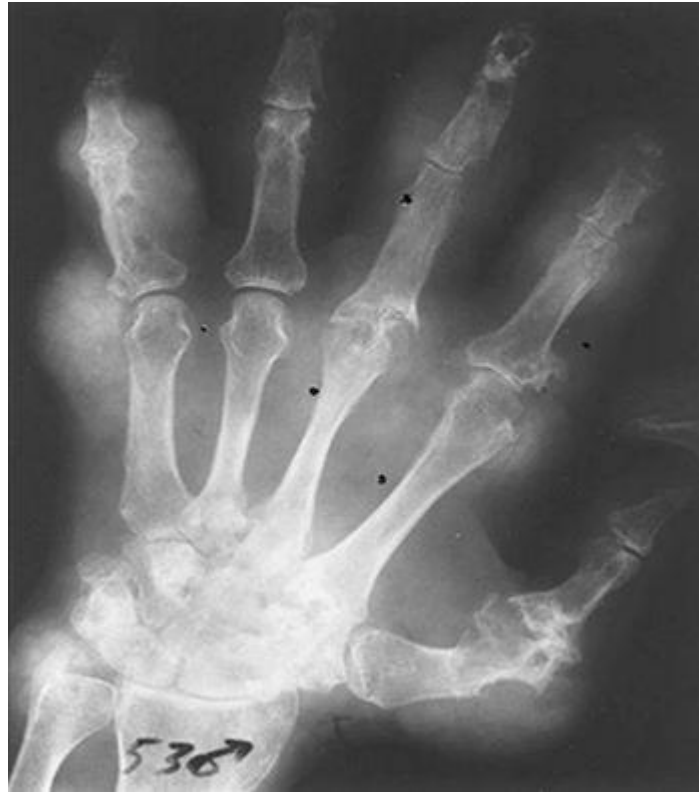

Aliaa Omar El-hady

Final answer:

Tophaceous gouty arthritis

.... the winner is Amg Amg...thanks to you all



Spot diagnosis (10)



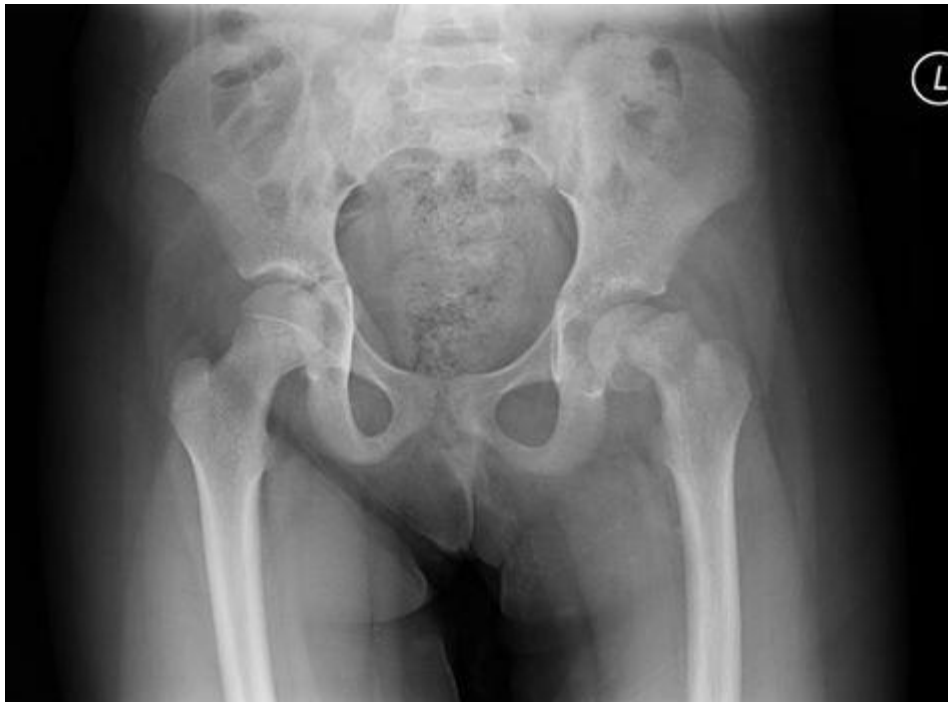

[Aliaa Omar El-hady](#)

Final answer:

Slipped capital femoral epiphysis of left side

...the winner is [Hemat Moustafa](#)....thanks to you all

